

Histopathological spectrum of papillary carcinoma thyroid – a 4 year retrospective analysis

Anupama Raj K¹, Benzy Paul², KA Aisabi³

¹Dr. Anupama Raj K, Assistant Professor, ²Dr. Benzy Paul, Associate Professor, ³Dr. KA Aisabi, Professor & Head, all the authors are affiliated to Department of Pathology, KMCT Medical College, Manassery, Kozhikode, Kerala, India.

Corresponding Author: Dr. Benzy Paul, Associate Professor, Department of Pathology, KMCT Medical College, Manassery, Kozhikode, Kerala, India. Email: drbenzypaul@gmail.com

Abstract

Introduction: Papillary carcinoma of thyroid is the most common malignant tumor constituting about 80% of all malignancies of thyroid. It has an indolent course with an excellent prognosis and numerous histological variants have been reported till date. Also various associated lesions are also being noted, of which Hashimoto's thyroiditis is one of the common lesions. **Objective:** 1) To analyze various histopathological features of papillary carcinoma thyroid. 2) To evaluate the presence or absence of Hashimoto's thyroiditis in the background of papillary carcinoma. **Design:** Hospital based cross sectional study. **Subject:** Histopathologically diagnosed cases of papillary carcinoma thyroid in a 4 year period. **Methods:** Retrospective analysis of histopathologically diagnosed cases of papillary carcinoma thyroid has been done. **Results:** Papillary carcinoma thyroid is more prevalent among females with most of the lesions showing conventional papillary pattern in 72.8% cases. Almost all the cases have the typical nuclear features described. Hashimoto's thyroiditis is seen in 44.2% of the cases. Papillary micro carcinoma seen in 17.1% patients. Multifocality is seen in 28.5%. The association between papillary carcinoma and Hashimoto's thyroiditis was evaluated using chi square test, p value = 0.001 and was found to be statistically significant. **Conclusion:** Our study has well correlated with the literature, with regards to epidemiological profile and the predominant histopathological pattern. Hashimoto's thyroiditis is predominant associated lesion.

Keywords: Hashimoto's Thyroiditis, Histopathology, Papillary Carcinoma Thyroid (PTC)

Introduction

Papillary carcinoma is the most common malignant tumor of thyroid gland and comprises about 80–85% of thyroid malignancies. They are biologically indolent, with an excellent prognosis (survival rates of >95% at 25 years) [1]. Most tumors are diagnosed in patients in the third to fifth decades of life. Female – male ratio is 2:1 to 4:1 [2,3]. Small nodules of PTC or micro-carcinomas (less than 1 cm in size) are usually of no clinical significance especially in young patients (less than 40 years), since such individuals have a 20-year survival of greater than 98% even with palpable tumors.

The tumors invade lymphatics leading to multifocal lesions and to regional node metastases. Multifocal papillary carcinomas constitute 20-30% of cases reported [4]. Microscopically, neoplastic papillae contain a central core of fibrovascular tissue lined by one or occasionally several layers of cells with crowded oval

nuclei. Cytologically, the nuclei show characteristic crowding, overlapping, clearing, grooves and intra nuclear pink cytoplasmic inclusions. Of all the associated lesions, Hashimoto's thyroiditis occupies a special place. Its relation with papillary carcinoma thyroid is a long term debated topic in literature and till date, studies establish that there was coexistent thyroiditis and carcinoma in 11–36% of patients [5]. In the present study we have retrospectively analysed the slides reported as papillary carcinoma, with special reference to its various histopathological features, nuclear morphologies, uni/multi focality and looked for any significance in the association between Hashimoto's thyroiditis and papillary carcinoma thyroid.

Materials and Methods

The cross-sectional study consists of retrospective histopathological analysis of papillary carcinoma thyroid, reported in a 4 year period in KMCT Medical College, Kozhikode. Multiple representative sections are taken

Original Research Article

from these specimens, which were processed by formalin fixation, paraffin embedded and stained by standard H and E method. Five to ten sections of the tumor studied in detail by two different pathologists and average of both observers was analyzed. Repeat deeper sections were taken from the respective blocks

wherever necessary. Special mention has been given to neoplasms with hashimotos thyroiditis as the associated lesion and the association of the same with papillary carcinoma is evaluated using SPSS and Microsoft excel analysis. There is no specific inclusion or exclusion criteria in this study.

Results

We had studied 70 cases of histopathologically confirmed papillary carcinoma thyroid over a span of 4 years in our institution. There were 616 cases of thyroidectomy specimens received in our department during this period, out of which, 70 cases were diagnosed as papillary carcinoma.

Of the 70 cases of papillary carcinoma, 59 were females and 11 males. Male: female ratio was 1:5.

53% of the cases were proven as neoplastic in FNAC samples, as per the Bethesda system of thyroid cytology reporting.

Among the papillary carcinoma cases, the conventional papillary pattern dominated (72.8%) which was followed by follicular variant of papillary carcinoma (15.7%) [Fig 2A]. There were 3 Warthin like variants [Fig 3A, 3B], 4 cases with combined papillary and follicular patterns and one tall cell subtype [TABLE-1]

Papillary microcarcinomas accounted to 12 out of 70 cases (17.1%) (Fig 2B). Among the studied cases, multifocality was noted in 20 cases (28.5%)

Almost all the cases showed the typical nuclear characteristics of crowding, overlapping, clearing, grooving and cytoplasmic pseudoinclusions, [Fig 1A, 1B] except for one case of tall cell variant of papillary carcinoma thyroid.

Psammoma bodies were noted in 50% of cases [Fig 1C], Lymphnode metastases were seen in only 9 cases.

Cystic papillary carcinomas accounted in 7 cases.

In the samples studied, there were different associated lesions in the adjacent thyroid tissue like, multi nodular goiter, adenomatous hyperplasia and even normal thyroid tissue. But among all, the most commonly noted associated lesion was hashimotos thyroiditis which was present in 31 out of 70 cases [Fig 3C]. In the four years of study, 84 cases of hashimotos thyroiditis were diagnosed. While looking for the association between these two lesions (hashimotos thyroiditis and papillary carcinoma thyroid), we found it was statistically significant, using chi square test, with a p value of 0.001.

Table-1: Histological variants of papillary carcinoma thyroid and their distribution.

Histological variants	Number of cases
Conventional papillary pattern	51
Follicular variant	11
Combined follicular + papillary pattern	4
Warthin cell variant	3
Tall cell variant	1

Table-2: Chi square test.

	Papillary carcinoma positive	Papillary carcinoma negative
Hashimotos thyroiditis positive	31	53
Hashimotos thyroiditis negative	39	532

P value =0.001 (statistically significant)

Discussion

The most common endocrine malignancy is thyroid cancer, which is more commonly seen in females. Among all the thyroid tumors, papillary carcinoma tops the position in its prevalence. In our study, we concentrate on the histopathological characteristics of the already diagnosed papillary carcinoma cases for a 4 year period, and evaluate any significance in the association between hashimotos thyroiditis and papillary carcinoma thyroid.

Based on recent data, thyroid cancer is the fifth most common cancer in women which presents in 20-55 years of age [6]. Papillary carcinoma thyroid can present as an asymptomatic thyroid nodule that presents as a neck mass [7]. According to the literature, early menarche, young parous women with recent pregnancy, all have an increased risk of this malignancy [8]. In our institution, among the malignant thyroid lesions of thyroid, papillary carcinoma is the commonest. For the last 4 years 70 cases of papillary carcinoma have been reported out of 616 thyroidectomy specimens. Females are commonly involved by this lesion (84.2%); male: female ratio being, 1:5.

Though, dietary iodine concentrations appear to influence the incidence of the papillary carcinomas, the most important relationship in regard to the etiology of papillary thyroid carcinoma is the association with radiation. In our study, Fine Needle Aspiration Cytology was done in a few cases, where 53% of cases were proven as neoplastic.

Papillary carcinomas will vary in its gross presentations. It can appear anywhere in the gland. The lesions are firm and usually white in color with invasive margins. Calcification is a common feature. In some lesions, cyst formation is seen. In fact, some lesions may be rarely almost completely cystic making diagnosis difficult [9]. In our study, there were 7 cases with cystic component.

Microscopically, most of our cases had the typical papillary pattern, with the characteristic nuclear features of nuclear crowding, overlapping, clearing, nuclear grooves and inclusions. There was a case of tall cell variant of papillary carcinoma, which showed less number of nuclear features.

Psammoma bodies are lamellations of calcifications produced by focal areas of infarction of the tips of papillae attracting calcium that is deposited on the dying cells [10,11]. Another proposed theory invokes the mechanism of intracellular accumulation of calcium by tumor cells that lead to their death and release of the calcium [12]. 50% of cases in this study showed psammoma bodies. Though, regional lymphnode metastasis is common in this lesion, our study reveals only 9 out of 70 cases with the same. Papillary carcinoma thyroid has numerous variants, of which the most important one is follicular variant of papillary carcinoma. We had 11 cases of follicular variant, which is the second most common subtype in this study. 72.8% of the cases had the typical conventional papillary pattern. We had one case of tall cell variant, and 3 cases of warth in like variant of papillary carcinoma.

Papillary microcarcinomas are those tumors which are less than 1cm in diameter. It is a very common incidental finding in autopsy studies (6-36%) and in thyroids removed for other reasons (5-24%) [13]. RET rearrangements are a frequent finding in papillary microcarcinoma and in a recent meta-analysis the prevalence of BRAFV600E mutation was reported as 47.48% [14,15]. The term 'papillary microtumor' has been proposed. This terminology excludes tumors in patients less than 19 years of age and tumors with metastases. 12 out of 70 cases (17.1%) showed papillary microcarcinoma in our study.

Multifocal papillary thyroid carcinomas (mPTCs) comprise about 20% to 30% of all papillary thyroid carcinomas [16]. These foci may occur from intraglandular metastases from a single dominant tumor or arise independently as unrelated neoplastic clones from a distinct progenitor cell [17,18]. Thus the two theories of de novo carcinogenesis and intrathyroidal metastasis are the prevalent explanations for the multifocality. In this study, out of 70 cases, 20 had multifocal papillary carcinoma thyroid (28.5%).

Association of Hashimoto's thyroiditis with papillary thyroid carcinoma was first put forward by Dailey, et al. in 1955 [19]. Okayasu, et al. was the person who found out a clear association between these two diseases among patients of different ethnic origin [20]. In our study, out of, 616 cases of thyroidectomies, 84 cases were diagnosed as hashimotos thyroiditis (13.63%). Among these, 31 cases had associated papillary carcinoma thyroid. That is, incidence of cases with both papillary carcinoma and hashimotos thyroiditis is 44.2%. Thus, the association between these two lesions was calculated using chi square test, and was found to be significant (p value =0.001).

Original Research Article

Seminal work by Fiore et al. on thyroiditis with papillary carcinoma showed high titers of thyroid antibodies ($p < 0.001$) compared to hashimotos thyroiditis alone [21]. The sustained inflammatory response in hashimotos thyroiditis may act as carcinogen. Hashimotos occasionally exhibits cytological alterations, nuclear modifications similar to those seen in carcinoma like RET/PTC rearrangement and BRAF mutations suggesting that the neoplastic and autoimmune disease share the same platform of molecular pathogenesis [22,23,24,25]. Thus explaining the possible relation between these two lesions.

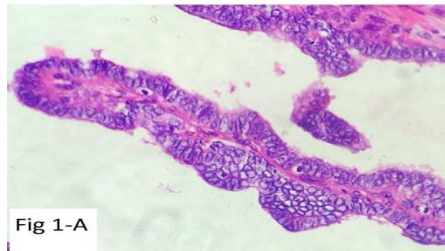

Fig 1-A

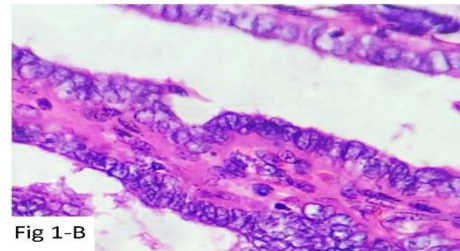

Fig 1-B

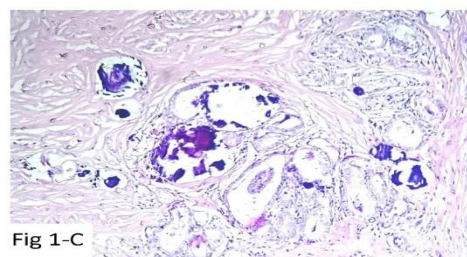

Fig 1-C

FIG1A & 1B– PHOTOMICROGRAPHS OF TYPICAL NUCLEAR FEATURES (CLEARING, CROWDING, OVERLAPPING, GROOVING) (H&E 40X)

FIG 1C– CONCENTRIC LAMELLATIONS OF CALCIFICATIONS FORMING PSAMMOMA BODIES (H&E 5X)

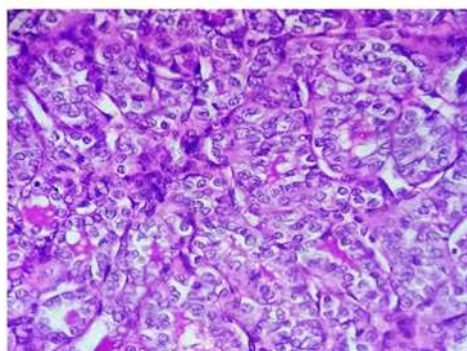

FIGURE 2-A

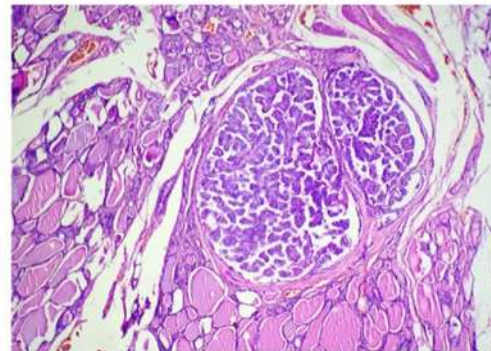

FIGURE 2-B

FIGURE 2A– H&E 40X—FOLLICULAR VARIANT OF PAPILLARY CARCINOMA THYROID

FIGURE 2B– H&E 5X– FOCUS OF PAPILLARY MICROCARCINOMA IN A MULTI NODULAR GOITRE.

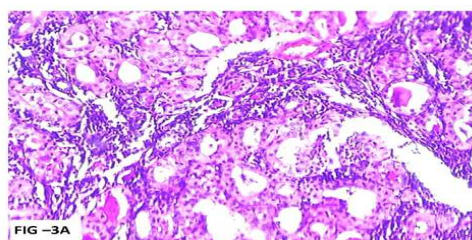

FIG -3A

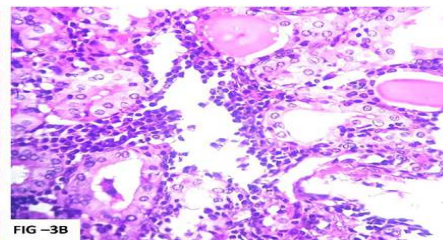

FIG -3B

FIGURE 3A & 3B– WARTHIN LIKE VARIANT OF PAPILLARY CARCINOMA (H&E, 10X AND 40X)

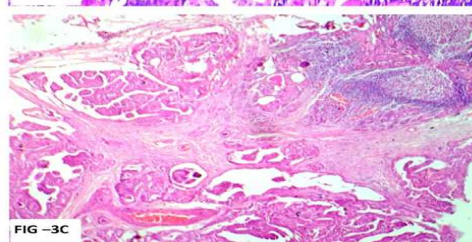

FIG -3C

FIGURE 3C– PAPILLARY CARCINOMA THYROID WITH HASHIMOTOS THYROIDITIS (H&E 5X)

Conclusion

1. Papillary carcinoma thyroid is the commonest malignancy of thyroid encountered in our department during the 4 year study period.
2. Females are more affected by this neoplasm, male: female ratio being, 1:5.
3. The most common histopathological pattern is the conventional papillary pattern, followed by follicular variant. Other rare variants like, warthin like variant and tall cell variants were reported in our study.
4. 17.14% of cases had papillary micro carcinomas and 28.5% of cases had multifocality which contributed to poor prognosis.
5. Among the associated lesions seen with the neoplasm, there was striking increase in hashimoto's thyroiditis. Upon calculation of the p value by chi square test, it was found that the association between hashimoto's and papillary carcinoma thyroid was significant, which correlated well with the previous literatures.

This study concludes that conventional papillary carcinoma thyroid is the most commonly encountered thyroid malignancy in Malabar region. Papillary thyroid carcinoma had a strong association with hashimoto's thyroiditis.

Authors Contribution: Dr. Anupama Raj.K. has made the conception and design of the study and has been involved in drafting the manuscript. Dr. Benzy Paul has done acquisition of data, analysis and interpretation of data. Dr. K. A Aisabi has given final approval of the version to be published.

Funding: Nil, **Conflict of interest:** None initiated

Permission from IRB: Yes

References

1. Rosai J, Carcangui ML, De Lellis RA. Tumors of the Thyroid Gland. Atlas of Tumor Pathology, Fascicle 5. Armed Forces Institute of Pathology: Washington, DC, 1992.
2. Baloch ZW, LiVolsi VA. Neuroendocrine tumors of the thyroid gland. *Am J Clin Pathol.* 2001 Jun;115 Suppl: S56-67.
3. Katoh R, Sasaki J, Kurihara H, Suzuki K, Iida Y, Kawaoi A. Multiple thyroid involvement (intraglandular metastasis) in papillary thyroid carcinoma. A clinicopathologic study of 105 consecutive patients. *Cancer.* 1992 Sep 15;70(6):1585-90.
4. Singh B, Shaha AR, Trivedi H, Carew JF, Poluri A, Shah JP. Coexistent Hashimoto's thyroiditis with papillary thyroid carcinoma: impact on presentation, management, and outcome. *Surgery.* 1999 Dec;126 (6): 1070-6; discussion 1076-7.
5. Jemal A, Siegel R, Xu J, Ward E. Cancer statistics, 2010. *CA Cancer J Clin.* 2010 Sep-Oct;60(5):277-300. doi: 10.3322/caac.20073. Epub 2010 Jul 7.
6. Gangadharan P, Nair MK, Pradeep VM. Thyroid Cancer in Kerala. In: Shah AH, Samuel AM, Rao RS. *Thyroid Cancer- An Indian Perspective.* Mumbai: Quest Publications;1999;17-32.
7. Sakoda LC, Horn-Ross, PL. Reproductive and Menstrual History and Papillary Thyroid Cancer Risk The San Francisco Bay Area Thyroid Cancer Study. *Cancer Epidemiology Biomarkers & Prevention.* 2002; 11: 51-57.
8. Hunt JL. Radiation induced thyroid diseases. *Pathology Case Rev.*2009;14:224-230.
9. Johannessen JV, Sobrinho-Simões M. The origin and significance of thyroid psammoma bodies. *Lab Invest.* 1980 Sep;43(3):287-96.
10. Hunt JL, Barnes EL. Non-tumor-associated psammoma bodies in the thyroid. *Am J Clin Pathol.* 2003 Jan;119(1):90-4.
11. Das DK. Psammoma body: a product of dystrophic calcification or of a biologically active process that aims at limiting the growth and spread of tumor? *Diagn Cytopathol.* 2009 Jul; 37 (7): 534-41. doi: 10.1002/dc.21081.
12. Rosai J, Tallini G. Thyroid gland. In: Rosai J editor. *Rosai and Ackerman's surgical pathology.* 10th ed. New York: Mosby Elsevier. 2011:487-564.
13. Roti E, degli Uberti EC, Bondanelli M, Braverman LE. Thyroid papillary microcarcinoma: a descriptive and meta-analysis study. *Eur J Endocrinol.* 2008;159 (6): 659-73.
14. Li F, Chen G, Sheng C, Gusdon AM, Huang Y, Lv Z, Xu H, Xing M, Qu S. BRAFV 600E mutation in papillary thyroid micro carcinoma: A meta-analysis. *Endocr Relat Cancer.* 2015 Apr; 22(2): 159-68. doi: 10.1530/ERC-14-0531. Epub 2015 Jan 15.

Original Research Article

15. Rosai J, LiVolsi VA, Sobrinho-Simoes M, Williams ED. Renaming papillary microcarcinoma of the thyroid gland: the Porto proposal. *Int J SurgPathol.* 2003 Oct;11 (4): 249-51.
16. Katoh R, Sasaki J, Kurihara H, Suzuki K, Iida Y, Kawaoi A. Multiple thyroid involvement (intraglandular metastasis) in papillary thyroid carcinoma: A clinicopathologic study of 105 consecutive patients. *Cancer.* 1992 Sep 15;70(6):1585-90.
17. Giannini R, Ugolini C, Lupi C, et al. The heterogeneous distribution of BRAF mutation supports the independent clonal origin of distinct tumor foci in multifocal papillary thyroid carcinoma. *J Clin Endocrinol Metab.* 2007; 92: 3511-6.
18. Shattuck TM, Westra WH, Ladenson PW, Arnold A. Independent clonal origins of distinct tumor foci in multifocal papillary thyroid carcinoma. *N Engl J Med.* 2005 Jun 9;352(23):2406-12.
19. Dailey ME, Lindsay S, Skahen R. Relation of thyroid neoplasms to Hashimoto disease of the thyroid gland. *Arch Surg.* 1955;70(2): 291–297.
20. Okayasu I, Fujiwara M, Hara Y, Tanaka Y, Rose NR. Association of chronic lymphocytic thyroiditis and thyroid papillary carcinoma. A study of surgical cases among Japanese, and white and African Americans. *Cancer* 1995;76:2312–2318.
21. Fiore E et al (2011) Hashimoto's thyroiditis is associated with papillary thyroid carcinoma: role of TSH and of treatment with Lthyroxine. *Endocr Relat Cancer.* 2011 Jul 1;18(4):429-37. doi: 10.1530/ERC-11-002. Print 2011 Aug.
22. Coussens LM, Werb Z. Inflammation and cancer. *Nature.* 2002 Dec 19-26;420(6917):860-7.
23. Kang DY, Kim KH, Kim JM et al. High prevalence of RET, RAS, and ERK expression in Hashimoto's thyroiditis and in papillary thyroid carcinoma in the Korean population. *Thyroid.*2007;17(11): 1031–1038.
24. Colotta F, Allavena P, Sica A et al. Cancer-related inflammation, the seventh hallmark of cancer: links to genetic instability. *Carcinogenesis.*2009Jul;30 (7): 1073 -81. doi: 10.1093/carcin/bgp127. Epub 2009 May 25.
25. Crawford S, Belajic D, Wei J et al. A novel B-RAF inhibitor blocks interleukin-8 (IL-8) synthesis in human melanoma xenografts revealing IL-8 as a potential pharmacodynamics biomarker. *Mol Cancer Ther.* 2008; 7 (3):492–499.

.....

How to cite this article?

Anupama Raj K, Benzy Paul, KA Aisabi. Histopathological spectrum of papillary carcinoma thyroid– a 4 year retrospective analysis. *Trop J Path Micro* 2018;4(2):220-225.doi: 10.17511/jopm.2018.i2.18

.....